



Editor-in-Chief:

Miaoqing Zhao, PhD., MD (Shandong First Medical University, Jinan, China)

Co-editor-in-Chief:

Lester J. Layfield, MD, (University of Missouri, Columbia, MO, USA)

Founding Editor & Editor-in-chief Emeritus:

Vinod B. Shidham, MD, FIAC, FRCPath (WSU School of Medicine, Detroit, USA)



## Quiz Case

# Squash surprise in an elderly female

Shruti Gupta, MD<sup>1</sup>, Suyash Singh, MS, MCh<sup>2</sup>, Niraj Kumari, MD, DNB<sup>1</sup>, Arvind Rajwanshi, MD, FRCPath<sup>1</sup>

<sup>1</sup>Department of Pathology, AIIMS, Raebareli, Uttar Pradesh, India.

<sup>2</sup>Department of Neurosurgery, AIIMS, Raebareli, Uttar Pradesh, India.



### \*Corresponding author:

Shruti Gupta,  
Department of Pathology,  
AIIMS, Raebareli, Uttar  
Pradesh, India.

[drshrutiml@gmail.com](mailto:drshrutiml@gmail.com)

Received: 30 October 2023

Accepted: 03 January 2024

Published: 25 May 2024

### DOI

10.25259/Cytojournal\_94\_2023

### Quick Response Code:



## QUIZ DESCRIPTION

A 57-year-old female presented with nausea, vomiting, and headache over a year. The patient had no specific complaints except for gradual weight loss over the past year. Computed tomography scan (CT) was done. T2-weighted sagittal images show an ill-defined T2 hyperintense cystic space occupying a lesion in the occipital lobe. There is ipsilateral compression of the occipital horn of the ventricle and disproportionate perilesional edema with midline shift [Figure 1a]. A craniotomy was performed on the suspicion of a glioma. Intraoperatively, the tumor was yellowish white non-vascular, and soft surrounded by viscous yellow fluid. The bits of tumor tissue sent for squash diagnosis were yellow, firm, and difficult to squash and spread. Rapid hematoxylin and eosin stain was performed.

Definitive sections were sent for histopathology and immunohistochemical staining was done.

## MORPHOLOGY QUIZ

1. What is the diagnosis based on the clinical history, imaging findings, and photomicrographs [Figure 1] provided?
  - a. Glioma
  - b. Meningioma
  - c. Metastatic carcinoma
  - d. Lymphoma
2. Which of the following immunohistochemical panels would be most useful for diagnosis?
  - a. CK7, CK20, TTF-1, GATA3, PAX-8, CDX2
  - b. CK7, CK20, Calretinin, WT1
  - c. IDH1/2, ATRX, P53
  - d. GFAP, Vimentin, NeuN

## Answers

1. (c) Metastatic carcinoma
2. (a) CK7, CK20, TTF-1, GATA3, PAX-8, and CDX2

## EXPLANATION

Squash smear cytology is a rapid and reliable method for intraoperative diagnosis of inflammatory and neoplastic brain lesions.<sup>[1]</sup>

Squash smears were moderately cellular and showed cohesive clusters and glandular arrangement of tumor cells against a thin mucoid background [Figure 1b-c]. The tumor cells had round to oval hyperchromatic nuclei and a moderate amount of cytoplasm. A focus shows calcification. The findings were suggestive of a non-glial lesion, possibly metastases. Histopathology sections showed well-formed glands and sheets of tumor cells with pools of mucin and psammoma bodies confirming the diagnosis of metastatic adenocarcinoma [Figure 2a-d].

The most common tumors leading to brain metastases include lung and breast followed by renal tumors. In the present case, the tumor cells showed strong immunopositivity for CK7 and were immunonegative for CK20 [Figure 2e and f]. In a female patient, CK7-positive and CK20-negative adenocarcinomas warrant the search for primary in the lung, breast followed by the uterus (endometrial), pancreas, and gallbladder.

## ADDITIONAL QUIZ QUESTIONS

3. Which of the following is the most common intracranial tumor?
  - a. Gliomas
  - b. Metastases
  - c. Meningioma
  - d. Lymphoma



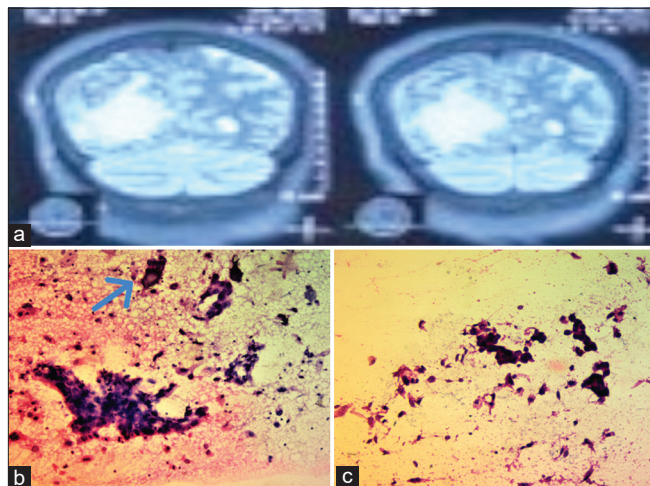

**Figure 1:** (a) Computed tomography (CT) image showing ill defined T2 hyperintense cystic space occupying lesion in the occipital lobe. (b-c) Squash cytology smears showing cohesive clusters of hyperchromatic tumor cells against a thin mucoid background and foci of calcification (blue arrow). (b, c: Hematoxylin and Eosin H&E, 200x and 40x).

4. Which of the following is a differential diagnosis of metastases to the brain?
  - a. Abscess
  - b. Parasitic infestation
  - c. Primary tumor-glioma/ependymoma
  - d. All of the above

## Answers

3. (b) Metastases
4. (d) All of the above

## EXPLANATION

The differential diagnosis of metastases to the brain includes primary tumors of the brain, parasites, and abscesses.

Squash cytology smears of glial tumors are cellular with specific cytomorphological features of the tumor cells. For instance, the squash smears of low-grade gliomas show sparse cellularity of tumor cells in a fibrillary background in contrast to high-grade gliomas which are characterized by hypercellularity, endothelial proliferation, necrosis, and mitoses. Necrosis is also often noted in cases of brain abscess, characteristically described as liquefactive necrosis. Fungal, tubercular, and parasitic infestation can also show necrotic background.

## BRIEF REVIEW OF TOPIC

Metastases to the brain are a known complication in approximately 20% of malignancies.<sup>[2]</sup> Brain metastases are often detected in CT and magnetic resonance imaging scans and previously known cases of malignancy during routine investigations. In most cases, metastases travel through the hematogenous route from lung tumors, breast carcinomas, renal cell carcinomas, and melanomas by breaching the blood-brain barrier.<sup>[3]</sup> Metastases are usually noted as intra-axial, intraparenchymal masses with a varied range of radiological differential diagnoses including gliomas, abscesses, and infections. Furthermore, in approximately 15% of cases, a primary tumor is not found.<sup>[4]</sup> In the index case, in the absence of any specific complaints elsewhere and a mass lesion in the brain, the suspicion of metastases was unlikely on clinical and radiological examination.

These cases are challenging and the surgeon relies on intraoperative diagnosis for immediate surgical management. In such scenarios, squash cytology can be reliably used to differentiate between metastatic from primary central nervous system neoplasms.

The squash smear cytomorphology depends on the type of primary tumor (adenocarcinoma, small cell carcinomas, melanoma, lymphoma, etc.). An algorithmic approach and workup with immunohistochemical markers can be useful for the detection of the primary tumor.



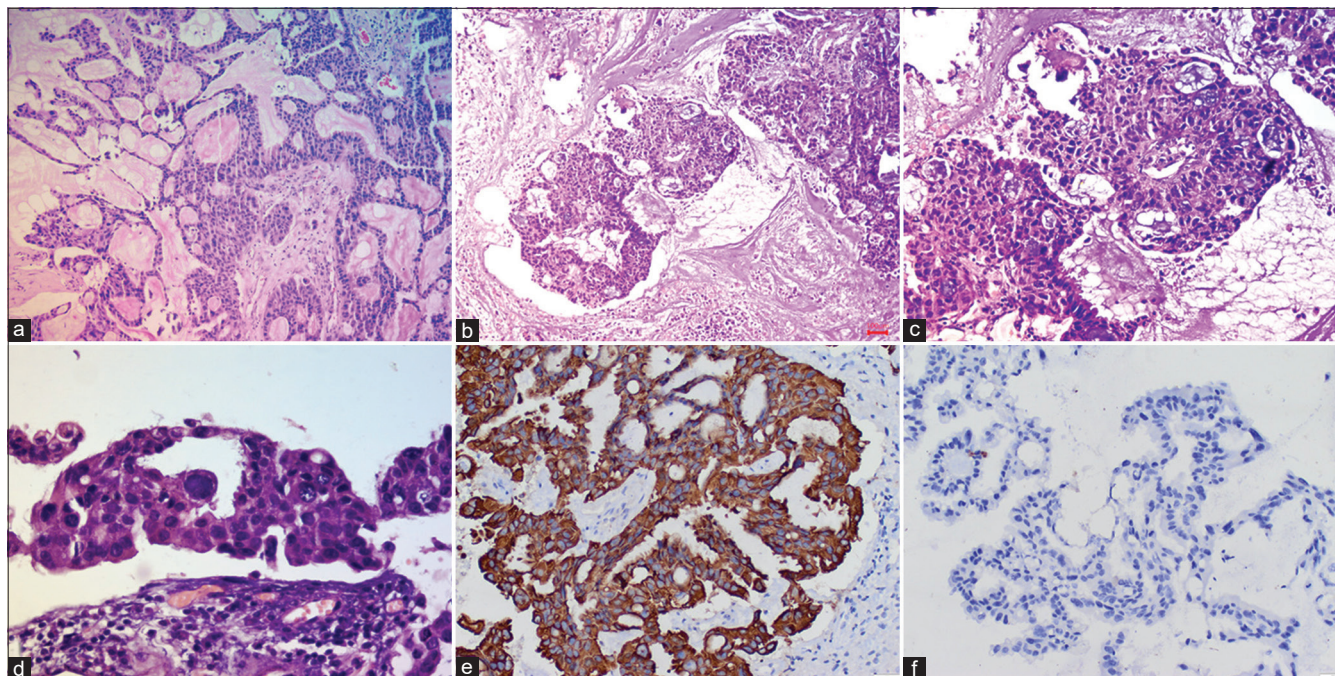

**Figure 2:** Microphotograph panel (a-d) showing well-formed glands and solid sheets of tumor cells with pools of mucin and focal calcification (hematoxylin and eosin stain) (a: 40x, b: 100x, c: 200x, d: 400x), (e) Tumor sections showing immunopositivity for CK20 200x (f) Tumor sections showing immunopositivity for CK20 [IPOX] 200x.

Immunohistochemical panel for morphologically designated adenocarcinoma of unknown primary involves the cytokeratin status (CK7 and CK20). Further organ-specific markers can be tested after analysis of CK7 and CK20 expression.<sup>[5]</sup>

In the index case, CK7 immunopositivity was found; however, the patient was lost to follow-up and further markers were not done.

Extensive radiological examination and accurate subtyping of the primary tumor enable the pathologist to choose the apt immunohistochemistry marker panel and document the origin of the tumor.

## SUMMARY

The awareness of metastatic carcinoma as a differential diagnosis on cytology and identification of cytomorphological features can guide the surgeon and management of the patient.

## ABBREVIATIONS

CT - Computed topography

CK - Cytokeratin

IPOX - Immunoperoxidase

## AUTHOR CONTRIBUTIONS

SG: Involved in diagnosis, conceptualization, drafting, and editing the manuscript. SS: Involved in patient management and editing the manuscript. NK: Involved in diagnosis and editing the manuscript. AR: Involved in reviewing and editing

the manuscript. All authors contributed to editorial changes in the manuscript. All authors read and approved the final manuscript. All authors have participated sufficiently in the work and agreed to be accountable for all aspects of the work.

## ETHICAL APPROVAL

This study was approved by the Institutional Ethics Committee AIIMS Raebareli, (approval no. 2024 -5 - OTH-EXP- 7).

Written informed consent was obtained from all the participants.

## FUNDING

Not applicable.

## CONFLICT OF INTEREST

Given his role in the International Editorial panel, Arvind Rajwanshi had no involvement in the peer-review of this article and has no access to information regarding its peer review. The authors declare no conflict of interest.

## EDITORIAL/PEER REVIEW STATEMENT

To ensure the integrity and highest quality of Cytojournal publications, the review process of this manuscript was

conducted under a **double-blind model** (authors are blinded for reviewers and vice versa) through an automatic online system.

## REFERENCES

1. Krishnani N, Kumari N, Behari S, Rana C, Gupta P. Intraoperative squash cytology: accuracy and impact on immediate surgical management of central nervous system tumors: Impact of squash cytology on immediate surgical management. *Cytopathology* 2012; 23:308-14.
2. Sacks P, Rahman M. Epidemiology of brain metastases. *Neurosurg Clin N Am* 2020;31:481-8.
3. Tyagi A, Wu SY, Watabe K. Metabolism in the progression and metastasis of brain tumors. *Cancer Lett* 2022;539:215713.
4. Balestrino R, Rudà R, Soffiatti R. Brain metastasis from unknown primary tumour: Moving from old retrospective studies to clinical trials on targeted agents. *Cancers (Basel)* 2020;12:3350.
5. Varadhachary GR. Carcinoma of unknown primary origin. *Gastrointest Cancer Res* 2007;1:229-35.

**How to cite this article:** Gupta S, Singh S, Kumari N, Rajwanshi A. Squash surprise in an elderly female. 2024;21:18. doi: 10.25259/Cytojournal\_94\_2023

HTML of this article is available FREE at:  
[https://dx.doi.org/10.25259/Cytojournal\\_94\\_2023](https://dx.doi.org/10.25259/Cytojournal_94_2023)

The **FIRST Open Access** cytopathology journal  
Publish in *CytoJournal* and **RETAIN** your *copyright* for your intellectual property  
**Become Cytopathology Foundation (CF) Member at nominal annual membership cost**  
For details visit <https://cytojournal.com/cf-member>

**PubMed** indexed  
**FREE** world wide **open access**  
**Online processing** with rapid turnaround time.  
**Real time** dissemination of time-sensitive technology.  
Publishes as many **colored high-resolution images**  
Read it, cite it, bookmark it, use RSS feed, & many----

 **CYTOJOURNAL**  
[www.cytojournal.com](http://www.cytojournal.com)  
Peer -reviewed academic cytopathology journal





# NextGen CelBloking™ Kits

**Frustrated with your cell blocks?  
We have a better solution!**

**Nano**

## Nano NextGen CelBloking™

Cell block kit to process single scattered cell specimens and tissue fragments of **any** cellularity.



**PATENT PENDING**



**Pack #1**



**Pack #2**

**Micro**

## Micro NextGen CelBloking™

For cellular specimens (more than 1 ml concentrated specimen with Tissuecrit more than 50%)



**PATENT PENDING**



**Pack #2**